M KAVITHA

06/11/2020 12:16:49

40 Years Female

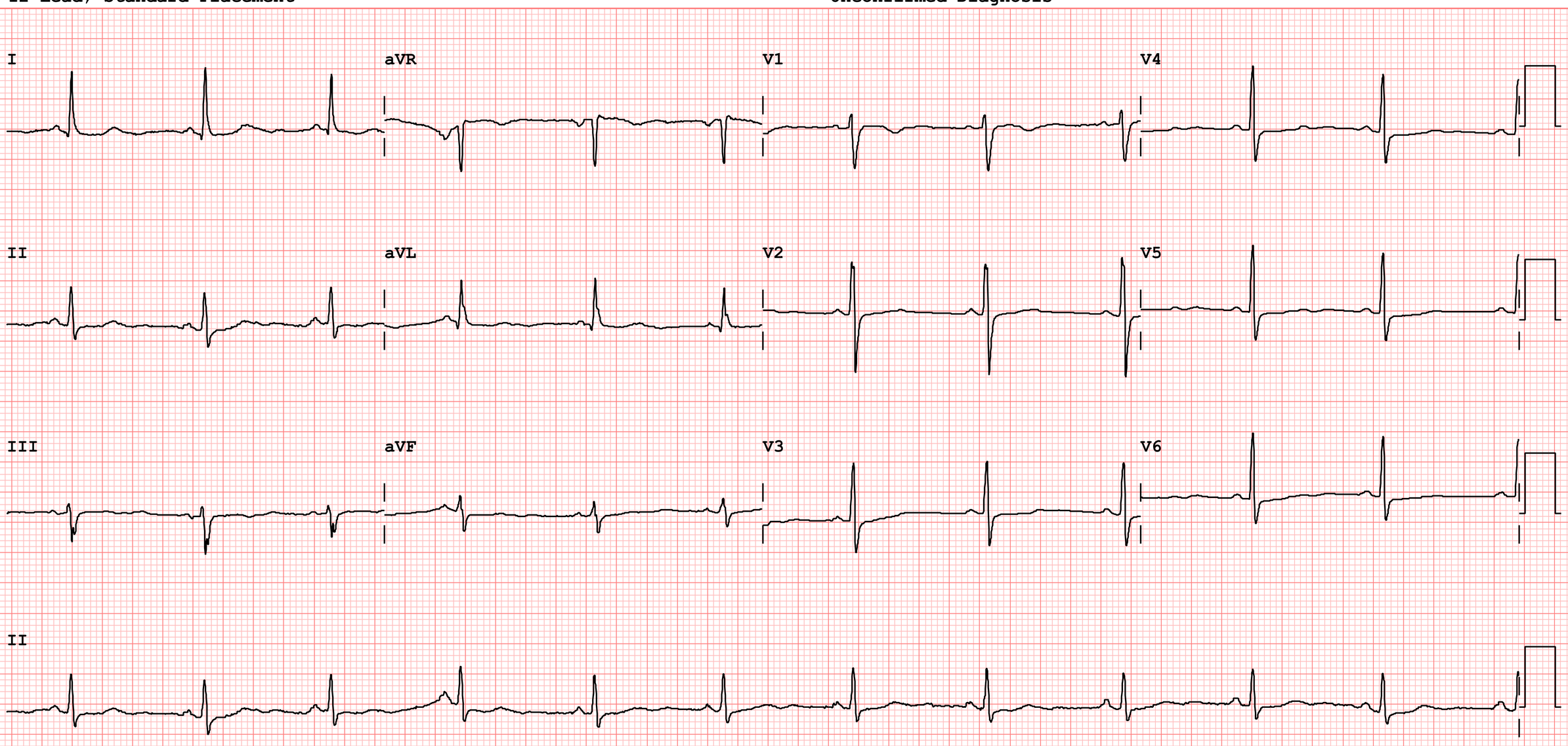
SRINIVASA HEART CENTRE,HNK,WGL.

Rate	69	. SINUS RHYTHM.....normal P axis, V-rate 50- 99
RR	870	. BORDERLINE SHORT PR INTERVAL.....PR int <120mS
PR	115	. BORDERLINE T ABNORMALITIES, ANTERIOR LEADS.....T flat or neg, V2-V4
QRSD	93	. BORDERLINE PROLONGED QT INTERVAL.....QTc >485mS
QT	471	. BASELINE WANDER IN LEAD(S) V5,V6
QTcB	505	
QTcF	493	
--AXIS--		
P	27	
QRS	-2	
T	69	

- BORDERLINE ECG -

12 Lead; Standard Placement

Unconfirmed Diagnosis



Device: Speed: 25 mm/sec Limb: 10 mm/mV Chest: 10.0 mm/mV F 60~ 0.15-150 Hz 100B CL P?